Morfologia nuclear



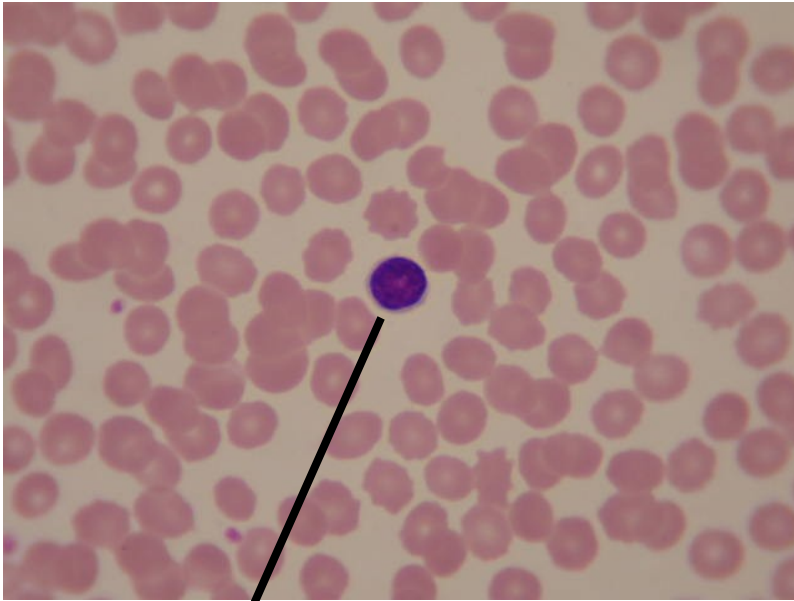

Linfócito



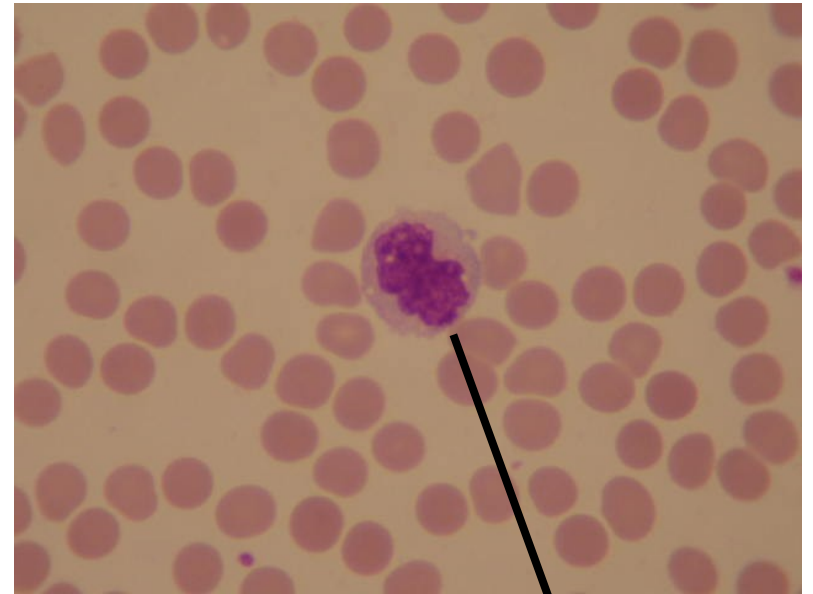

Monócito



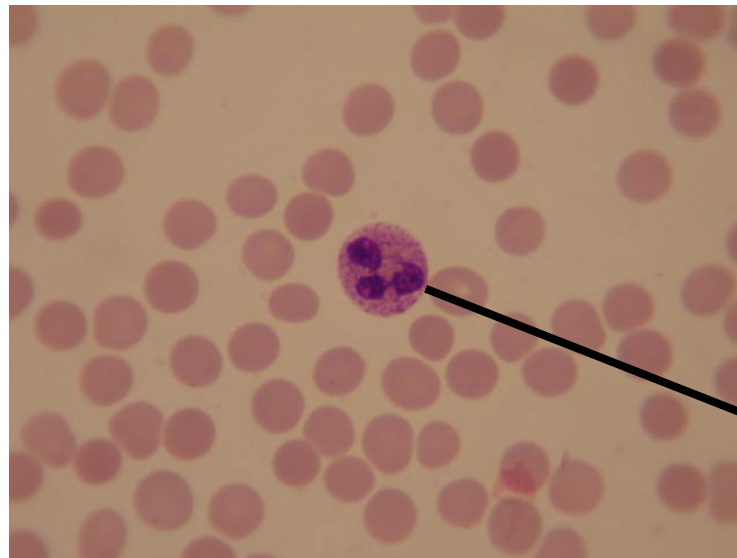

Neutrófilo

Ovócitos de lagosta

MO – Azul de alcian e PAS

Pré vitalogênico

Células
foliculares

ovogônias

MET

MEV

ovogônia



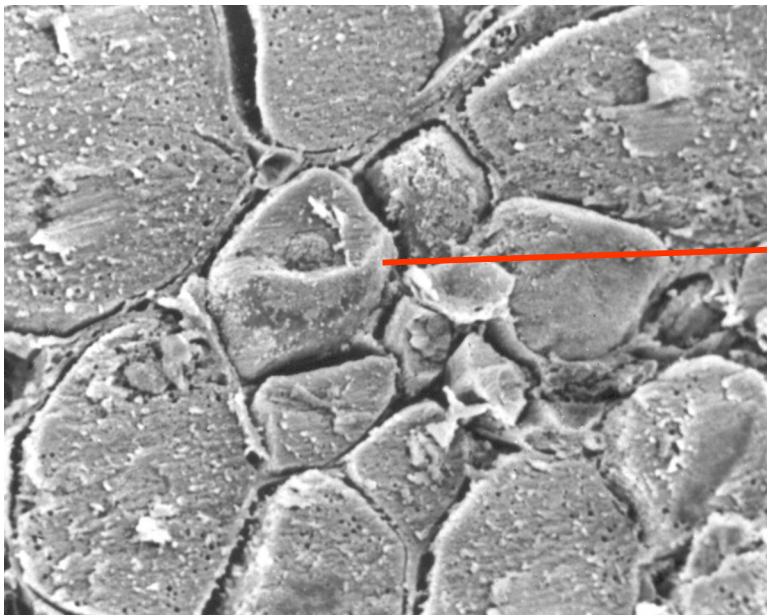

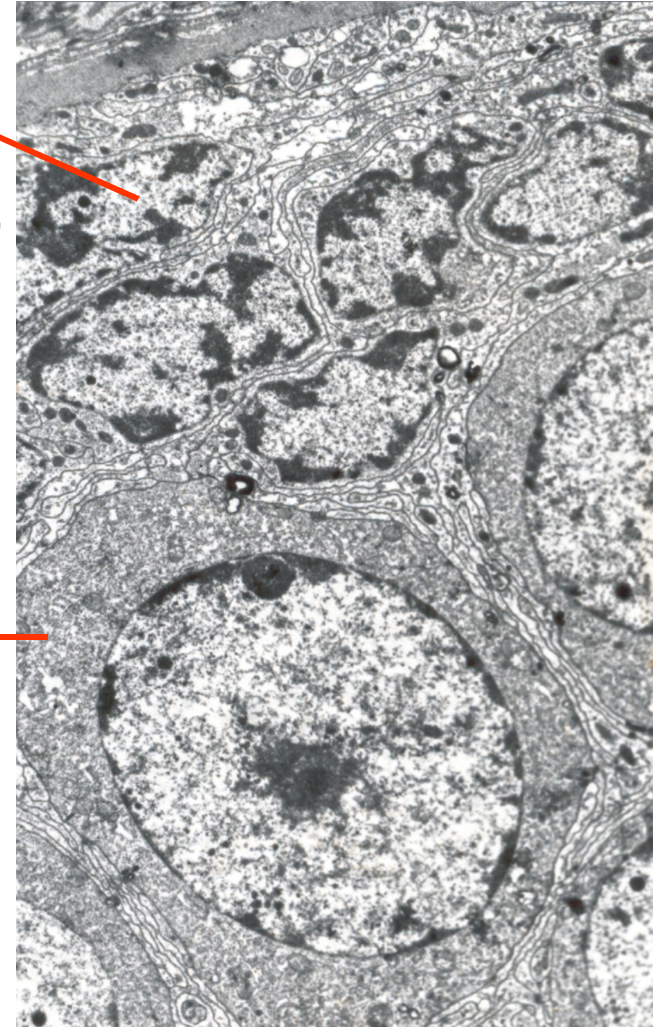

Ovócito de Lagosta - HE



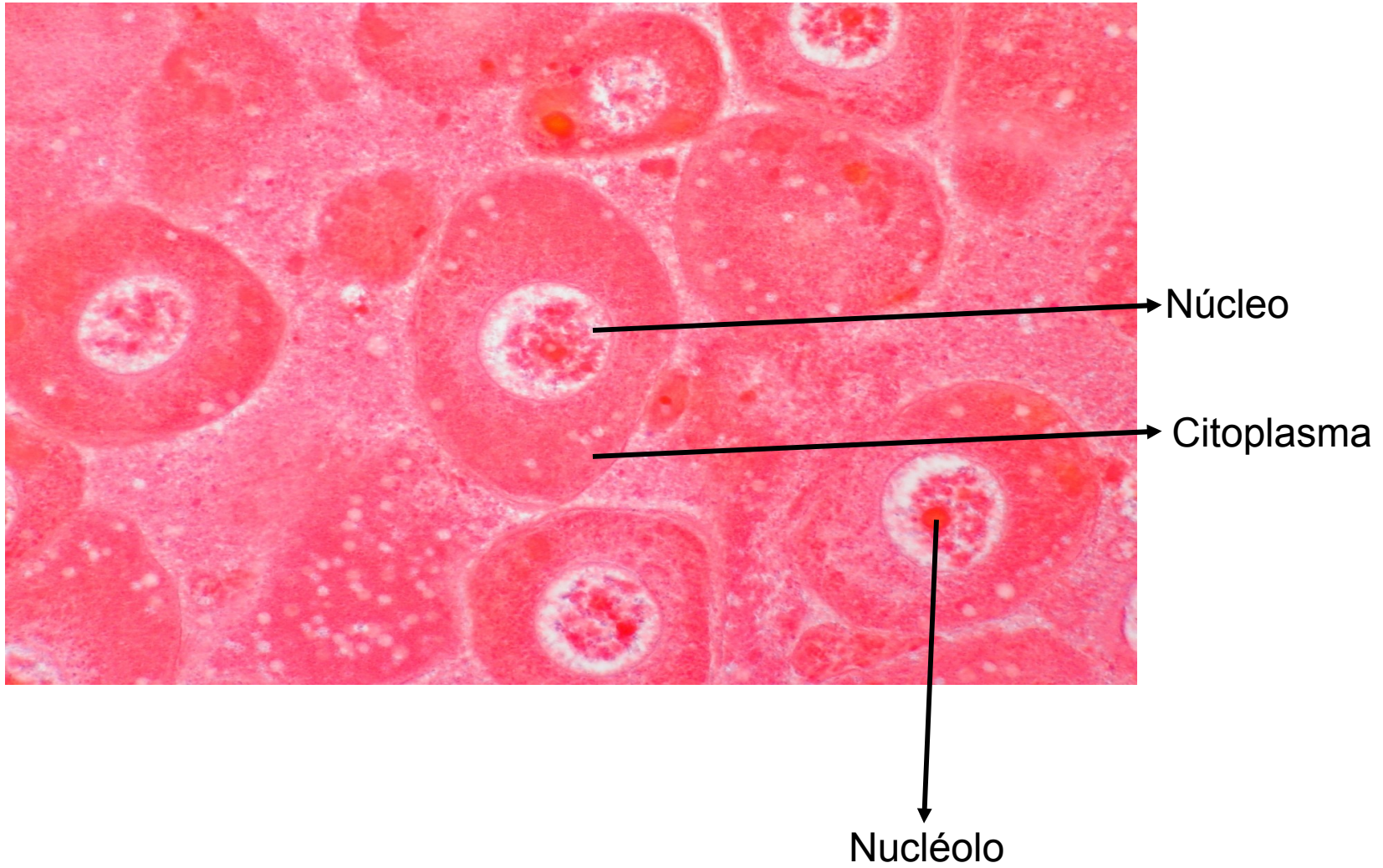

Ovócito de Lagosta - HE

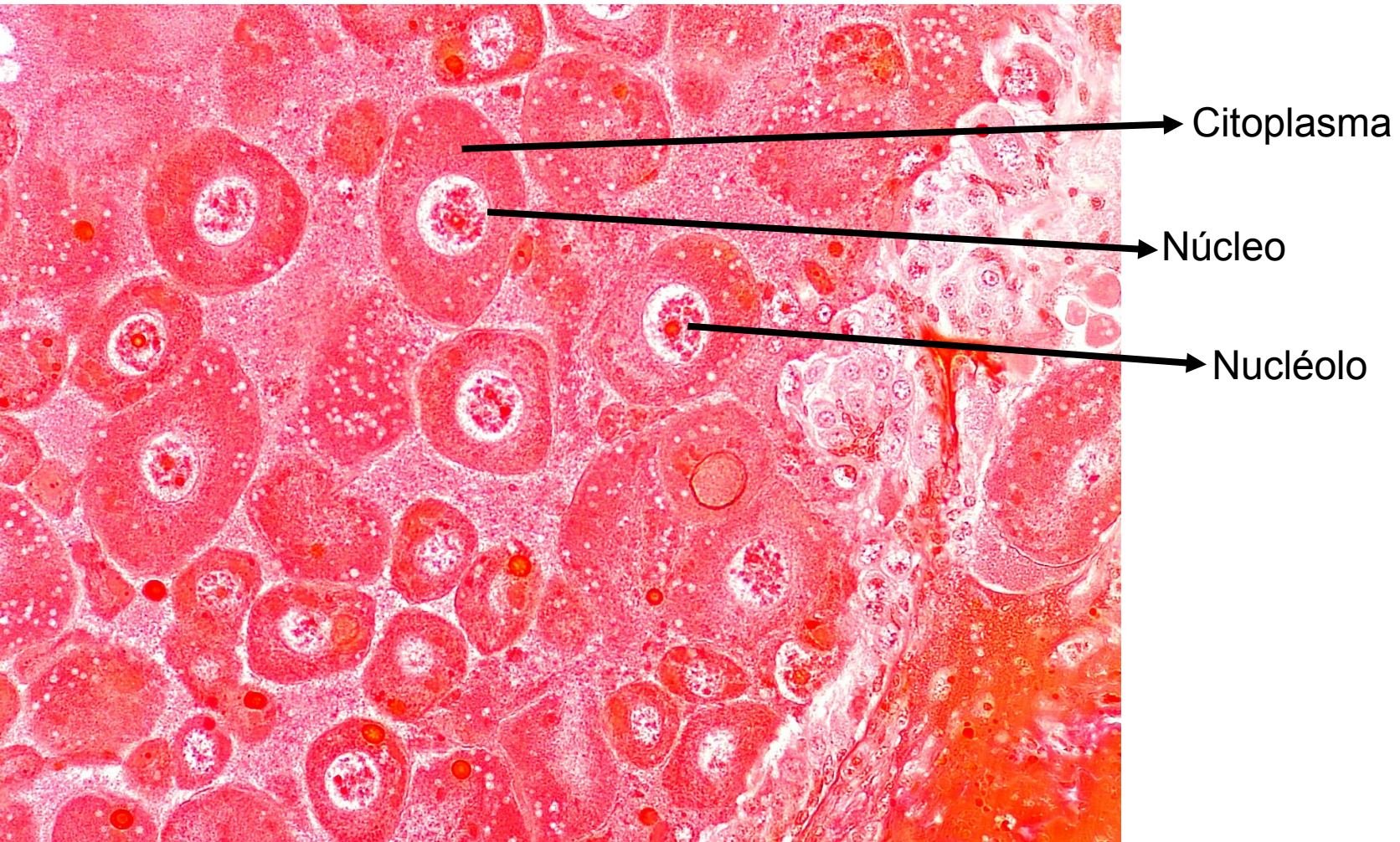

Ovário de Rata – Azan-
Mallory

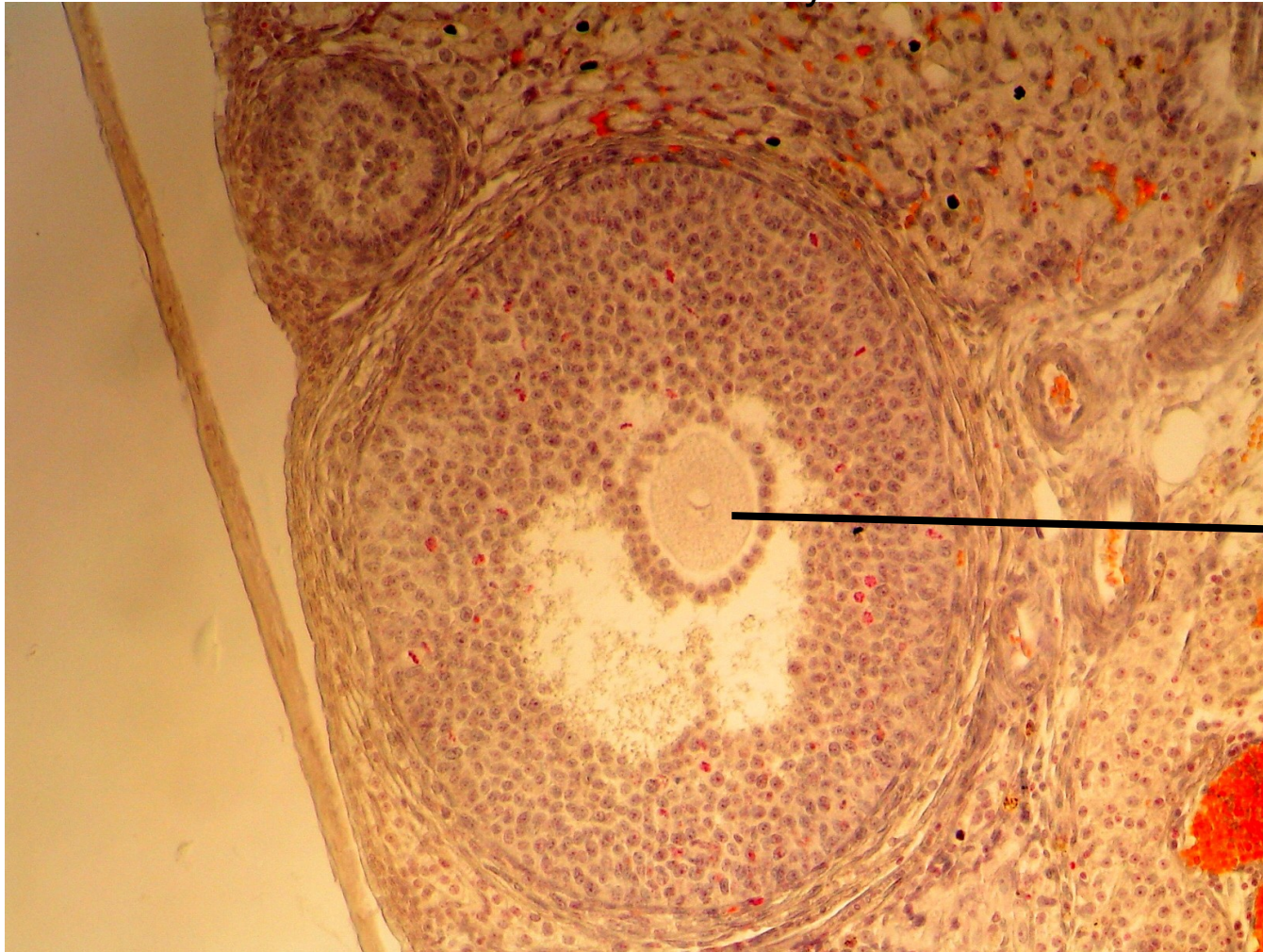

→ Ovócito primário

Ovário de Rata - Azamallory

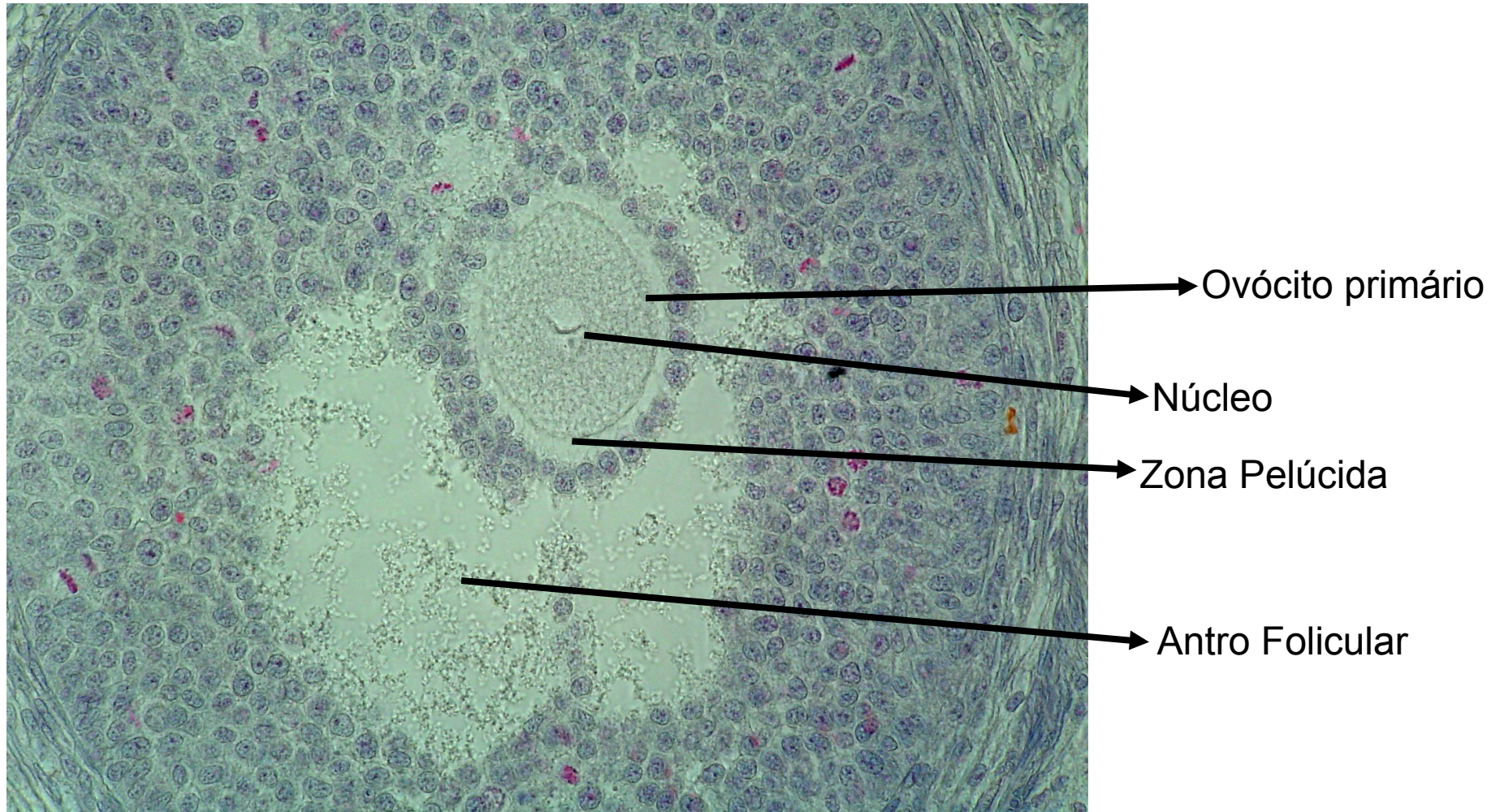

Epidídimo de rato - Azamallory

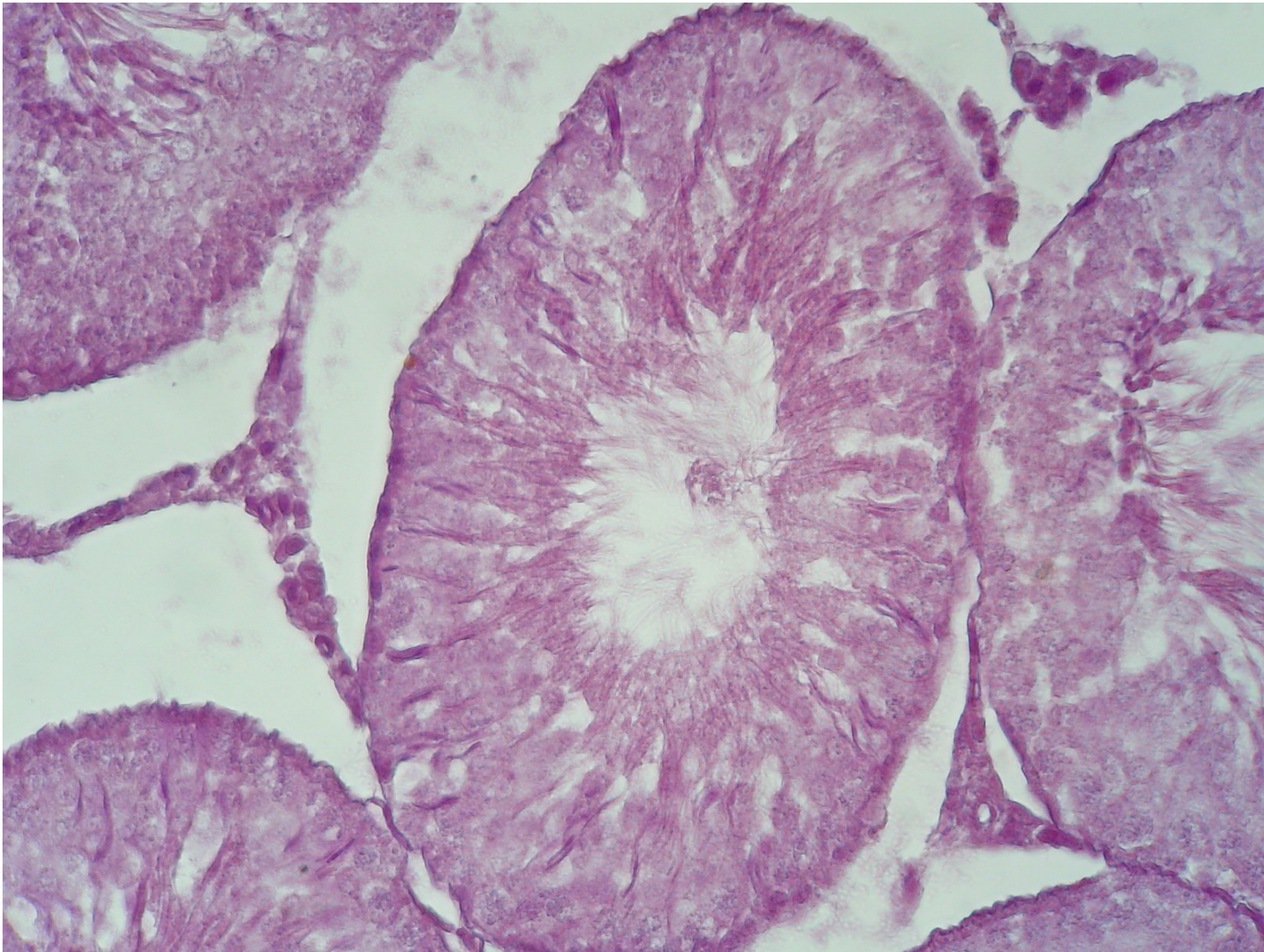

Dra. Maria Izabel Gallão

Epitélio pseudoestrificado (epidídimo
de rato) - Azamallory

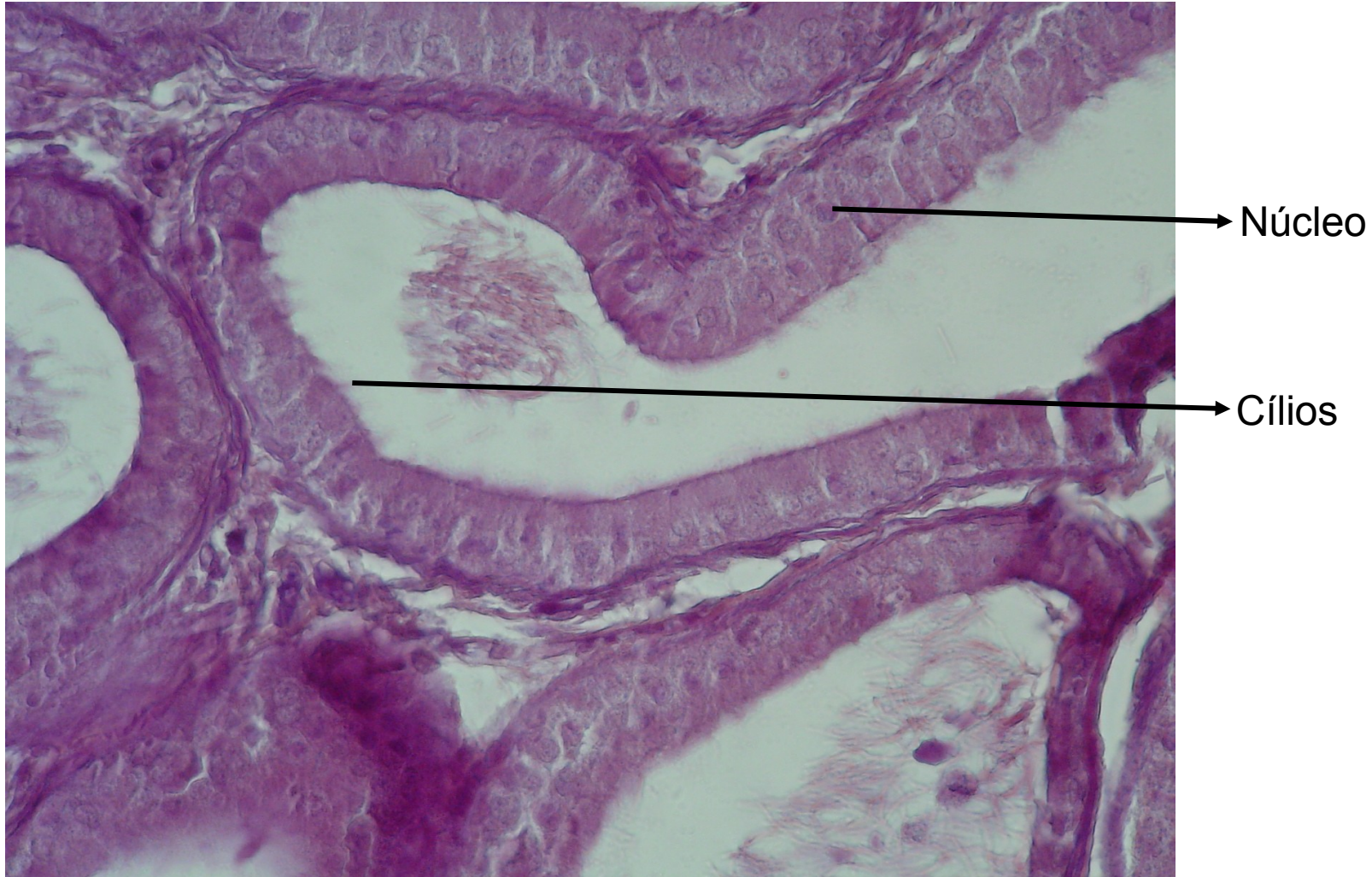

Testículo de camarão - HE



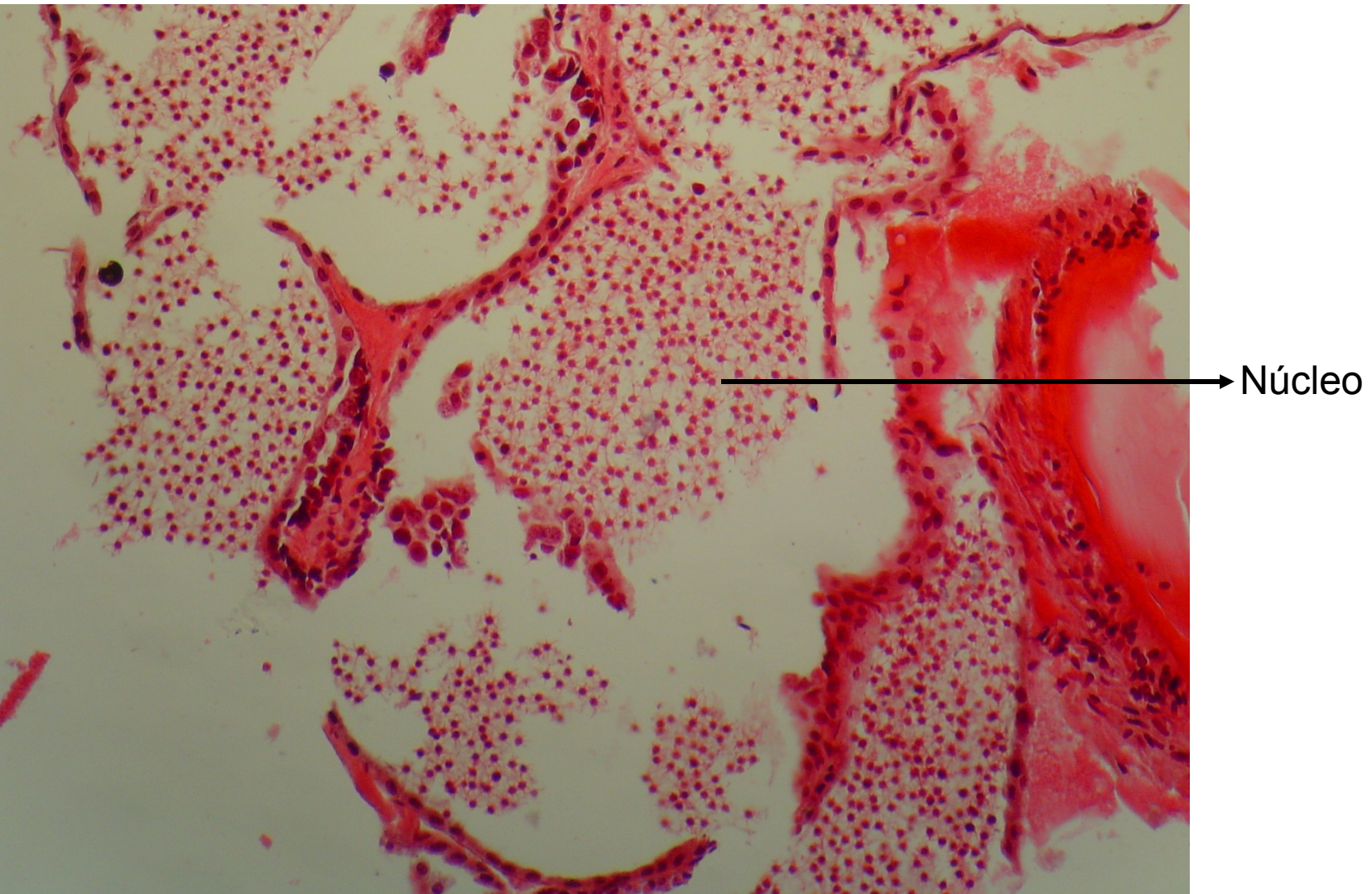

Testículo de camarão - HE

Espermatozoíde



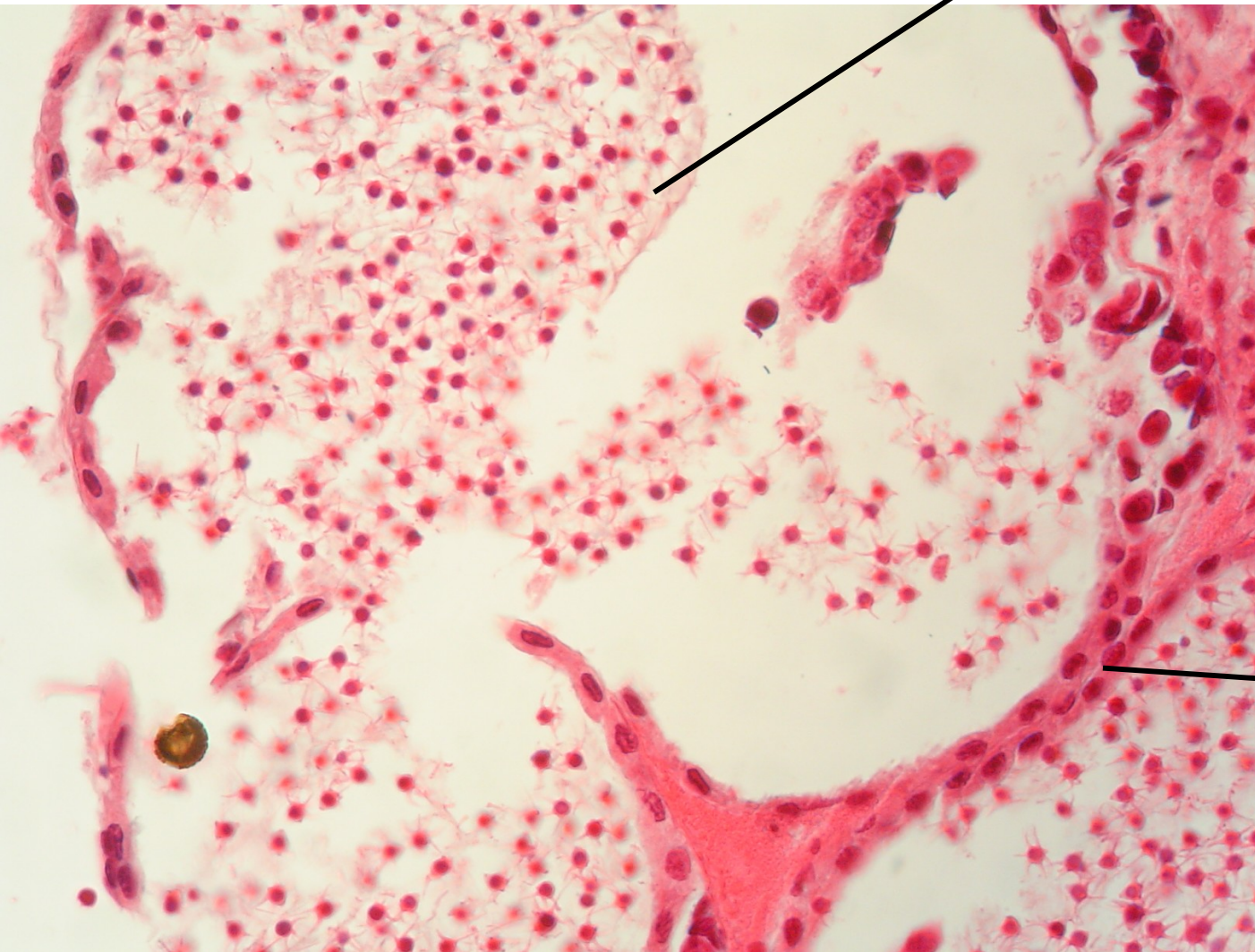

Epitélio de
sustentação -
pavimentoso